



Vaginal or Fecal Contamination Which Contributes to Parasite Existence in Urine Sediment

Forman Erwin Siagian ^{a*}

^a Department of Parasitology, Faculty of Medicine, Universitas Kristen Indonesia, Jakarta, Indonesia.

Author's contribution

The sole author designed, analyzed, interpreted and prepared the manuscript.

Article Information

DOI: <https://doi.org/10.9734/ijpr/2024/v13i3288>

Open Peer Review History:

This journal follows the Advanced Open Peer Review policy. Identity of the Reviewers, Editor(s) and additional Reviewers, peer review comments, different versions of the manuscript, comments of the editors, etc are available here: <https://www.sdiarticle5.com/review-history/117870>

Minireview Article

Received: 20/03/2024

Accepted: 23/05/2024

Published: 25/05/2024

ABSTRACT

Aims: intended to deepen our knowledge to date regarding parasites that might found in urine sediment as consequences of vaginal or fecal contamination during voiding

Discussion: Urine in the bladder is a sterile waste product composed of water soluble nitrogen products. But during voiding, the passage of the urine through lower/outer portion of the urinary tract might come across normal microbiota which function in maintaining the urothelial integrity and preventing urinary tract infection (UTI), as well as promoting local immune function. Parasites and parasitic ova may be seen in urinary sediments as a result of fecal or vaginal contamination. Identification of parasites in centrifuged deposits of urine sediment is a relatively rare occurrence in clinical practice but still must be considered carefully, whether as a consequence of contamination or definite causes of infection. Two of the common parasite found in urine sediment are *Trichomonas vaginalis* and *Enterobius vermicularis*. Urine collection procedure must be explained briefly to the patient along with appropriate informed consent prior obtaining the sample.

Conclusion: The possibility of parasites being found in urine sediment remain to happen. An in-depth analysis needs to be carried out to determine whether this occurs due to vaginal or rectal contamination or whether it is due to a definitive infection occurring in the urinary tract.

*Corresponding author: Email: forman.siagian@uki.ac.id;

Keywords: *Trichomonas vaginalis*; *enterobius vermicularis*; centrifugation; contact; urinalysis; non-pathognomonic.

1. INTRODUCTION

Parasitic diseases with its characteristics of tissue tropism [1] may develop slow and causing chronic ailment that facilitate other infection to happen [2,3]. In most cases, it exhibits unclear, non-specific symptoms [4] along with non-pathognomonic physical signs [5] and make it difficult to withdraw and conclude a parasite based diagnosis [6]. Through brief medical history and physical examination, doctor can choose what lab or radiology test appropriate for the patient's subjective complaint [7]. The definite diagnosis is primarily based on the result of laboratory tests result or radiographic findings [8,9]. The commonly applied method for making correct diagnosis of a parasitic diseases include anamnesis, physical examination and laboratory/supporting examination [10], including urinalysis [11,12], that confirmed diagnosis.

“Urinalysis is the examination of urine for certain pattern of physical properties, solutes, cells, casts, crystals, organisms, metabolomes or certain particulate matter” [13-15]. “Because the procedure and steps of urinalysis is easy to conduct, economically affordable, and productive in terms of the result, it is recommended as part of the initial examination of all adult hospitalized patients” [16] and should always be recommended to be reiterated as clinically needed [17]. The rationale and technique of urinalysis are always straightforward [18]. Nevertheless, “various circumstances, whether patient based (excessive exercise. Excessive food consumption etc.) or transportation based (time from collection to analysis or handling the specimen), may alter the final information obtained after analysis conducted [19]. Sometime, urinalysis can reveal parasite during microscopic examination” [11,12,16]. This mini review intended to deepen our knowledge to date regarding parasites that might found in urine sediment as consequences of vaginal or fecal contamination during voiding.

2. CHARACTERISTIC OF URINE

As study conducted by Rotter et al [20] revealed the instability of urine's composition based on time (e.g., delay in processing) [20,21], temperature [20,22] and on the addition of preservatives [22,23]. “Urine contrasts substantially in ion and other solute constituent

from plasma and destined to accommodates harmful and filthy substances” [24] that must be initially stored for some time prior to voiding- the bladder then acts as the storage site for this waste product until higher-order centers within the central nervous system initiate the voiding process, which then in order to do so is quickly removed the urine into the urethra, located on the inferior aspect of the bladder [25]- an activity conducted when it is socially suitable to do so.

As soon as it leaves the body by urination, its makeup is altered [20–25]. Following the right procedures for sample collection, handling, and storage is essential to preserving the sample's integrity and, by extension, the analysis's outcome [26]. Urine collected from the first void, also known as "morning urine," is thought to be the most representative sample for analysis purposes when compared to spot urine, such as when assessing microalbuminuria [27]. This is because urine that has accumulated in the bladder over night is more concentrated [28], which gives insight into the kidneys' ability to concentrate [29,30], and makes it possible to detect traces of substances in concentrated rather than diluted samples [31]. There are consistent correlations between gender and/or diet and urinary element concentrations [31].

Other urine specimen kinds, such as random collection, 2-hour postprandial collection, or 24-hour collection—each with a distinct purpose—can be arranged in accordance with predetermined guidelines. It helps doctors interpret and identify the source of bloody urine, abdominal pains, burning sensations, or any other problems related to micturition [35] by screening and monitoring medication metabolites [32], diagnosing metabolic diseases [33], and treating urinary tract infections [34].

Urine should be ideally examined as soon as possible [34,35], or at least within the first hour after the collection (unless preservative agent/condition added) [36] due to the instability of some urinary components (cells, casts, and crystals) [31]. If not possible, the sample should be refrigerated at 4^o C for up to 24 hours [37], which will slow down the decomposition process without the application of additional preservatives [38]. Any specimen older than 24 hours without any treatment at all should not be used for urinalysis [35-38].

There are two methods to obtain a urine specimen: non-invasive (for example, urine bags, pads, or clean catch) [43] and invasive (for example, catheter or SPA) techniques [44]. Spontaneous voiding is the main non-invasive technique, such as commonly used in cases of dysfunctional voiding [45] although other strategies may be used in children who cannot yet control their voiding, such as the use of bag urine [46]. In contrast, urethral catheterization [47] and suprapubic bladder puncture [48] are the two invasive procedures commonly applied nowadays. Urine collection preference order are as follows: cystocentesis [39], followed by sterile urinary catheterization [40], followed by mid-stream void [41] and last but not least contaminated first void [42].

The fundamental principle of either approach is to obtain the best specimen without any external contamination.

3. PARASITOLGY URINALYSIS

Urine tests can surely make a definite diagnosis of parasitic infections [11-13]. In the era of automated machine-based analysis [13-16], these parasitic organisms are easily overlooked [14] because it is not available in the system or possible overlapping between parasite morphology [15], and though doing things manually becomes inconvenient, subjectively and clinically [16], but applying microscopic examination of urinary sediments is very important for the diagnosis of these parasitic organisms [11]. Several actively motile organisms that can be seen morphologically in urine are *Trichomonas vaginalis* with its distinctive pyriform appearance, undulating membrane and actively moving flagellae [49], Microfilaria of *Wuchereria* spp or *Brugia* spp [50] which usually found in urinary sample with specific appearance of achylous hematuria [51], *Schistosoma hematobium* eggs in urine which usually increased number of eggs is shed in the urine around midday, so an optimum urine specimen for diagnosis should be collected at noon [52], and other rare organisms such as *Balantidium coli* [53] and even *Paramecium* [54].

In the context of urinary parasites, the incidence is clinically rare compared to GI tract parasites [10-12,55,56]. The rarity perhaps due to mild or transient or even non-specific symptom which sometime make it unnoticed/neglected [57] even overlooked [58] by clinician or lab tech. Incidental finding in routine urine examination is seldom

reported [12,59,60] ; even though from the laboratory work perspective, urine is consistently appraised as a flawless material for making correct diagnostic out of clinical sample due to its simpleness to collect, directly applicable and conveniences to the patient because of its non-invasiveness [11].

Parasites that may be found in urinary sediments include *Trichomonas vaginalis* [11,61], *Enterobius vermicularis* [11,62], and *Schistosoma haematobium* (Chronically infected adults pass few eggs in the urine, which are often missed when current diagnostic methods are used) [11,63]. Except for *S. haematobium*, parasites and parasitic ova are usually present in urine sediment as a result of vaginal or fecal contamination [64,65]. The next section will briefly focus on the parasitic contamination which can be detected in urinalysis.

3.1 *Trichomonas vaginalis* and how it Contaminated Urine

Trichomoniasis is the commonest non-viral sexually transmitted disease [66], and it is caused exclusively by the protozoan flagellate *T. vaginalis* [49,61,66]. Although highly prevalent in specific sub population namely reproductive age of sexually active women [67], but unfortunately it was often leave unnoticed in other sub groups of potentially infected population such as male [68]. These findings raise concerns about a surge in transmission to and between sexual partners, especially if those concerned engage in promiscuous practices [69,70]. Trichomoniasis increases both transmission and acquisition of HIV among women [71]. Anderson et al [72] studied African women suffer from co-infection of trichomoniasis and HIV and they revealed that successful treatment for *T. vaginalis* can decrease the potency of HIV genital shedding. Trichomoniasis also reported to give rise to horrifying adverse birth outcomes of pregnancy [73], which has raised wide spread concern regarding *T. vaginalis* detection [74] and increased the need for highly sensitive diagnostic tests [75,76].

As an obligate extracellular parasite [77], this flagellate invaded and then occupied right on the facet of the epithelium of the urogenital tract, especially the cervical epithelium [78]. They acquire its energy via anaerobic pathways where they obtain glucose or maltose and used it as their own primary carbon and energy commencement [79]; its existence in this specific

milieu maintained via contact dependent cytolysis of epithelial cell [80].

Trichomoniasis is a gender-related parasitic infection mainly exert influence on women with roughly calculated to have a global ratio prevalence of 8.1% among women compared to only one percent among men [81]. Surprisingly, most men are capable of briskly remove the infection, because infection only lasts transiently and self-limiting [82] a condition which made male with trichomoniasis often referred as Trichomonads asymptomatic carrier [83]. This discrepancy perhaps facilitated by the differences in the specific urogenital micro-environments which directly affecting trichomonad ability to exists and conduct its pathogenesis [77]. "*T. vaginalis* benefited from an iron-rich environment in the vagina, especially during menstruation because iron, an essential nutritional and metabolic element for *T. vaginalis* parasitism available in higher concentrations during menses and seems to be entangled in the resistance to complement lysis and contributes to the immune evasion" [82]. On the other hand, this parasite confronted with a belligerent and dangerous milieu of zinc-rich surrounding in the prostatic glands [84]. Zinc is a known antioxidant, anti-inflammatory and also antimicrobial chemical substance which act as first line of defense in humans [85]. A preliminary report conducted by Krieger and rein [86] revealed that men with lower amount of zinc in their prostatic secretions (<1.6 mM) are more tolerate to *T. vaginalis*, a condition which facilitate them to agonize chronic trichomonads prostatitis.

Trichomonas vaginalis replicates by binary longitudinal fission, with mitotic division of the nucleus [87]; even though study conducted by Yusof and Kumar [88] confirms that multiple modes of nuclear division do exist in *T. vaginalis* and are a precursor to progeny formation. The life cycle of this parasite possesses a trophozoite form without a cystic stage. However, the presence of non-proliferative and non-motile, yet viable and reversible spherical forms with internalized flagella, denominated pseudocysts, has been commonly observed for this parasite [89]. There is no evidence regarding existence of this parasite in the external environment outside its host; it seems that the parasite's survivability outside the host is questionable [90].

This parasite stays in the female lower genital tract [67,68,71,72] while for the male patient, it occupies the epithelial urethra and prostate

[68,76]. It is responsible of causing trichomoniasis in women that is usually characterized by vaginitis with a thin purulent discharge accompanied by vulvar and cervical lesions, abdominal pain, or dysuria [91,92]. The incubation period is 5–28 days. In men, the infection can be asymptomatic or have characteristics of urethritis, epididymitis, and prostatitis [68,76,92]. Trichomoniasis is usually diagnosed by direct wet mount microscopy analysis of vaginal swab sample [93,94], which has an average sensitivity of 60 to 80 percent for detection of the motile *T. vaginalis* organisms.

In urine specimens which actually come from female patient, it is believed that the presence of *T. vaginalis* represents vaginal contamination [92], specifically is contaminated by organisms from the vaginal discharge [64,65]. Despite the fact that the midstream clean-catch technique is commonly used for urine collection [42,64], contaminated urine cultures are commonly happening with distressing regularity [64,65]. Practically in the hospital/clinic, the midstream clean-catch procedure is tedious to describe and because of that it is commonly not performed correctly by patients, costly for supplies, often embarrassing for patients, staff and or lab technician, and sometime also of unproven benefit [95]. However, all these risks must be minimized by the hospital good clinical practice [96] so that the urine collected is free of contamination and the results of the urinalysis examination are not biased. Sufficient explanation in a brief informed consent is a mandatory prior to specimen collection [97].

A clean catch urine sample or specimen [46] is one of the least invasive procedures for a urine culture or urinalysis. The clean catch method aims to intercept any microorganisms from the skin of the penis or vagina and also from vaginal discharge from contaminating the urine specimen [98]. It is mandatory for the patient to follow the clean catch process to have accurate results from an uncontaminated sample.

Some clinics provide a clean catch kit consisting of a plastic container with a lid, a label for the patient to write their name on, and an individually clean and wrapped moist towel. Others ask that the patient to use soapy water to clean their perineal and genital region instead of providing a moist towel. Note that for best urinalysis result, it is important to collect a urine sample midstream [34]. This means that the patient should start urinating, then stop the flow, followed by put the

collection container underneath their genital area and then release the urine flow again and collect it in sufficient amount (not too much or too little). The patient can usually see similar instructions to those below listed on a laminated instruction sheet posted in the clinic bathroom.

Female patients should use a packaged, moist towel to clean the vulva and perianal areas starting from front to back. Repeat with a second moist towel. On the other hand, male patients should retract the foreskin from the penis if necessary and use the packaged towel to clean the penis from the tip to the base. Repeat with second towel.

Female patients should then spread their labia with one hand and start urinating into the toilet. With the other free hand, put the urine container under the genital area to catch the stream of urine without touching any skin. Male patients should retract the foreskin if necessary with one hand and start urinating into the toilet. Then, position the urine container with the other hand to catch the stream without touching any skin.

Patients must be instructed not to fill urine to the top of the sterile container. No more than half a container is necessary. Place the lid on the container and set it on the sink or someplace stable while the patient finish urinating into the toilet. Screw the lid securely on the container and wipe it off. The patient must wash their

hands and drop off the container to the laboratory as instructed.

3.2 *Enterobius vermicularis* and how it Contaminated Urine

Enterobius vermicularis, also called pinworm, is one of the most common nematode infections in the world. Originally, *E. vermicularis* was named *Oxyuris vermicularis* [99]. Humans are the only known natural host for this pinworm; as the result of study conducted by Paknazhad et al [100] in Iran regarding paleoparasitological evidence active enterobiasis in a female adolescent residing in ancient Tehran over 7000 years ago. Transmission highly facilitated in area where individuals living in overcrowded urban slum areas [101] and spread more easily within families where closed contact is imaginable [102].

Enterobiasis or Oxyuriasis commonly occurs in children [103]. Transmission is via fecal-oral route, either directly by hand, e.g., in children with finger sucking habit [104] (this route of infection named auto infestation) or indirectly through contaminated toys, clothing, toilette seat, bedding, eating utensil, food, or other articles, or even during sexual contact, especially oral sex with an infected person, including men having sex with men and women having sex with women [105]. Most infections are asymptomatic [99,103,105]. The cure rate is actually high (up to >90%) [106], but unfortunately recurrences are quotidian [107].

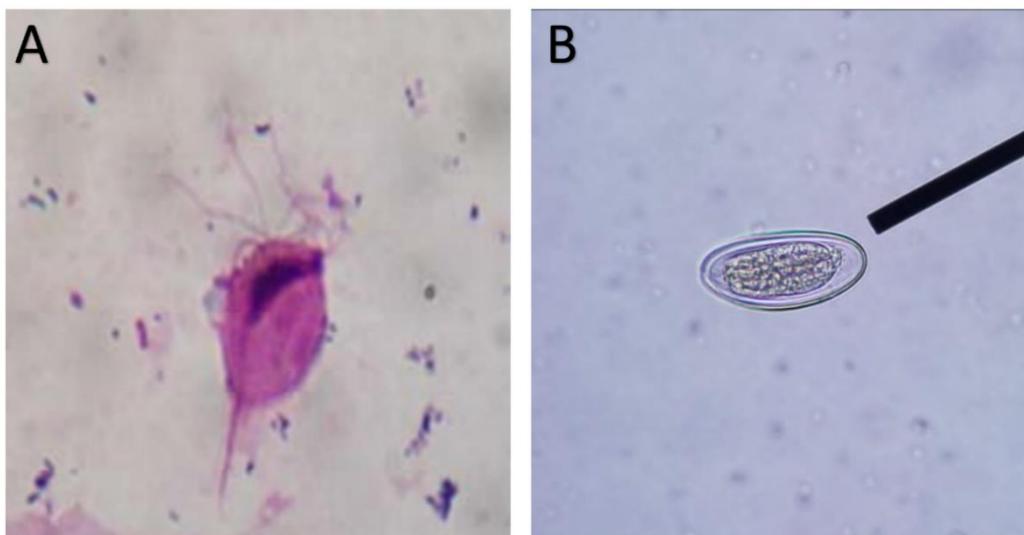

Fig. 1 A. *Trichomonas vaginalis*, 1 B. the egg of *Enterobius vermicularis* (courtesy dept. of Parasitology, Faculty of Medicine, Universitas Kristen Indonesia, Jakarta-Indonesia)

Asymptomatic Enterobiasis or Oxyuriasis occurred, approximately 30 to 40% of infested patients do not show any clinical symptoms of the disease [108]. For symptomatic patients, the most common presenting symptom is nocturnal pruritus ani and with addition of possible perineal pruritus [109]. The worms emerge from the anal canal at night till dawn in order to lay down their eggs in the perianal region; thus, pruritus is worst at those times. It is precisely under these conditions that contamination of urine can occur. For example, children who have previously experienced enterobiasis, then for other reasons (for example, suspected urinary tract infections) need to have their urine checked; If urine sampling is not done carefully and does not follow good clinical practice and correct sampling protocols, urine being collected can pass through the perineal area and become contaminated with *Enterobius* eggs [110].

Because urinary tract infection is particularly common in young girls and *Enterobius vermicularis* (pinworm) is one of the most prevalent worms found in children worldwide encourages Ok et al [111] to search and explore a possible relationship between urinary tract infection among young girls, with or without urinary tract infection, with Enterobiasis, they reported that urinary tract infections may be related to pinworms. When a urinary tract infection is diagnosed in young girls, cellulose tape should also be applied to both the perianal and the perineal regions on at least three consecutive occasions in order to find the primary source. The diagnosis of enterobiasis is best established by using the cellophane tape test [103,106]. The sensitivity of one single test is around 50%; however, the sensitivity increases to approximately 90% with tests performed on three different consecutive mornings [112]. Whenever a pinworm is envisaged in the perianal area or the stool, a morpho-parasitological analysis of the worm will relinquish a definitive diagnosis of enterobiasis. Because mature pinworms and eggs are not normally excreted in the stool, copro-parasitological examination is not suggested.

The urinary tract is actually rarely affected by this worm and only few cases have been scarcely reported. Sammour et al [113] report a case of bladder infestation by mature female worms of *E. vermicularis* in a woman presenting with irritative voiding symptoms. While Zahariou et al [114] reported an extremely rare manifestation of enterobius vermicularis infection since an

intestinal-breeding worm is rarely found in the male genital tract of a patient complaint with mild voiding difficulties such as urgency, frequency, nocturia, dysuria, mild low back pain or perineal discomfort. The patient's prostatic secretions showed a large number of inflammatory cells and several eggs. These reports showed us that, urinary tract involvement in enterobiasis can also be an active ectopic infection, rather than contamination and this is become the main reason to look carefully and determined whether it is caused by an active ectopic infection or just contamination [115-117].

4. CONCLUSION

The possibility of parasites being found in urine sediment remain to happen. Both *T. vaginalis* and *E. vermicularis* are remain as the public health problem, especially in specific population of poor urban areas, and transmission among member of those sub population remain ensue which facilitated by closed contact and poor hygiene practice. An in-depth and careful analysis needs to be accomplish to determine whether this occurs due to vaginal or rectal contamination or whether it is due to a definitive infection occurring in the urinary tract.

ACKNOWLEDGEMENTS

The author would like to thank Mr Urip Susiantoro, a well trained lab tech in the dept. of Parasitology, faculty of Medicine, Universitas Kristen Indonesia, Jakarta-Indonesia for his microscopy photography on *E. vermicularis* egg and *T. vaginalis* (courtesy dept. of Parasitology, faculty of Medicine, Universitas Kristen Indonesia, Jakarta-Indonesia)

COMPETING INTERESTS

Author has declared that no competing interests exist.

REFERENCES

1. Silva Pereira S, Trindade S, De Niz M, Figueiredo LM. Tissue tropism in parasitic diseases. Open Biol. 2019;9(5):190036. Available: <https://doi.org/10.1098/rsob.190036>
Accessed on: 2019 Jun 28;9(6):190124.
2. Godkin A, Smith KA. Chronic infections with viruses or parasites: breaking bad to make good. Immunology. 2017;150(4): 389-396.

- Available:<https://doi.org/10.1111/imm.12703>
3. Blitz J, Riddle MS, Porter CK. The Risk of Chronic Gastrointestinal Disorders Following Acute Infection with Intestinal Parasites. *Front Microbiol.* 2018;9:17. Available:<https://doi.org/10.3389/fmicb.2018.00017>
 4. Liu H, Fan H, Huang X, Jiao Y. The clinical characteristics and outcomes of patients with fever of unknown origin caused by parasitic infection. *Medicine (Baltimore).* 2021;100(16):e25538. Available:<https://doi.org/10.1097/MD.00000000000025538>.
 5. Khurana S, Gur R, Gupta N. Chronic diarrhea and parasitic infections: Diagnostic challenges. *Indian J Med Microbiol.* 2021;39(4):413-416. Available:<https://doi.org/10.1016/j.ijmmb.2021.10.001>
 6. Zhang J, Xu J, Tang W, Mo R, Shang D, Lu J, Li Z, Wang X, Shi D, Xie Q, Xiang X. Clinical characteristics and pathogen spectra of parasitic infections in a tertiary hospital of Shanghai: A 13-year retrospective study. *Front Public Health.* 2022;10:993377. Available:<https://doi.org/10.3389/fpubh.2022.993377>
 7. Peterson MC, Holbrook JH, Von Hales D, Smith NL, Staker LV. Contributions of the history, physical examination, and laboratory investigation in making medical diagnoses. *West J Med.* 1992;156(2):163-5.
 8. Gale MS. *Diagnosis: Fundamental Principles and Methods.* *Cureus.* 2022;14(9):e28730. Available:<https://doi.org/10.7759/cureus.28730>
 9. Committee on Diagnostic Error in Health Care; Board on Health Care Services; Institute of Medicine; The National Academies of Sciences, Engineering, and Medicine; Balogh EP, Miller BT, Ball JR, editors. *Improving Diagnosis in Health Care.* Washington (DC): National Academies Press (US); The Diagnostic Process. 2015;2. Available:<https://www.ncbi.nlm.nih.gov/books/NBK338593/>
 10. Lou J, Yu Y, Dai F. Laboratory Test for Diagnosis of Parasitic Diseases. *Radiology of Parasitic Diseases.* 2016:25–46. Available:https://doi.org/10.1007/978-94-024-0911-6_6.
 11. Siagian FE. Parasites Observed in Urine Sediments: A Rare but Convincing Truth *Asian Journal of Research in Infectious Diseases.* 2023;14(4):39-48 Available:<https://doi.org/10.9734/AJRID/2023/v14i4305>
 12. Raj S, Yadav A. Parasites observed in urine sediments: A learning from incidental rare species. *IP Journal of Diagnostic Pathology and Oncology,* 2023;8(1):13-21. Available:<https://www.jdpo.org/html-article/18508>
 13. Echeverry G, Hortin GL, Rai AJ. Introduction to urinalysis: Historical perspectives and clinical application. *Methods Mol Biol.* 2010;641:1-12. Available:https://doi.org/10.1007/978-1-60761-711-2_1
 14. Englar RE, Dial SM, Englar R, Englar RM, Dial SE. Assessing Urine's Physical Properties. In Englar RE, Dial SM (ed). *Low-Cost Veterinary Clinical Diagnostics.* 2023. Available:<https://doi.org/10.1002/9781119714521.ch12>
 15. Bouatra S, Aziat F, Mandal R, Guo AC, Wilson MR, Knox C, et al. The human urine metabolome. *PLoS One.* 2013;8(9):e73076. Available:<https://doi.org/10.1371/journal.pone.0073076>.
 16. Wilson ML, Gaido L. Laboratory diagnosis of urinary tract infections in adult patients. *Clin Infect Dis.* 2004;38(8):1150-8. Available:<https://doi.org/10.1086/383029>.
 17. Lim LL, Goyal N. Hospital clinical practice around urinalysis is an important opportunity for antimicrobial stewardship improvement activities. *Infect Dis Health.* 2021;26(4):243-248. Available:<https://doi.org/10.1016/j.idh.2021.05.001>
 18. Collins L, Sathiananthamoorthy S, Rohn J, Malone-Lee J. A revalidation and critique of assumptions about urinary sample collection methods, specimen quality and contamination. *Int Urogynecol J.* 2020;31(6):1255-1262. Available:<https://doi.org/10.1007/s00192-020-04272-x>.
 19. Giovanni B. Fogazzi GB. Chapter 4 – Urinalysis. Ed(s): Floege J, Johnson RJ, Feehally J. *Comprehensive Clinical Nephrology (Fourth Edition),* Mosby, 2010:39-55, ISBN 9780323058766.

- Available:<https://doi.org/10.1016/B978-0-323-05876-6.00004-6>.
20. Rotter M, Brandmaier S, Prehn C, Adam J, Rabstein S, Gawrych K, Brüning T, Illig T, Lickert H, Adamski J, Wang-Sattler R. Stability of targeted metabolite profiles of urine samples under different storage conditions. *Metabolomics*. 2017;13(1):4. Available:<https://doi.org/10.1007/s11306-016-1137-z>.
 21. Over S. The effect of delay in processing on urine particle analysis. *Sysmex Journal International*. 2002;12(1):9-12.
 22. van Berkel EAT, Schel O, Boer AK. Influence of the storage temperature on urine analysis in timed samples. *Ned Tijdschr Klin Chem Labgeneesk* 2010;35:173-174
 23. Wang X, Gu H, Palma-Duran SA, Fierro A, Jasbi P, Shi X, Bresette W, Tasevska N. Influence of Storage Conditions and Preservatives on Metabolite Fingerprints in Urine. *Metabolites*. 2019;9(10):203. Available:<https://doi.org/10.3390/metabo9100203>.
 24. Ajiboye T, Ogunbiyi O, Omotola E, Adeyemi W, Agboola O, Onwudiwe D. Urine: Useless or useful “waste”? Results in *Engineering*. 2022;16:100522. Available:<https://doi.org/10.1016/j.rineng.2022.100522>
 25. Lanzotti NJ, Tariq MA, Bolla SR. Physiology, Bladder. [Updated 2023 May 1]. In: StatPearls [Internet]. Treasure Island (FL): StatPearls Publishing; 2024. Available:<https://www.ncbi.nlm.nih.gov/books/NBK538533/>
 26. Lloyd CEM, Johnes PJ, Pemberton JA, Yates CA, Jones D, Evershed RP. Sampling, storage and laboratory approaches for dissolved organic matter characterisation in freshwaters: Moving from nutrient fraction to molecular-scale characterization. *Science of The Total Environment*. 2022;827:154105. ISSN 0048-9697. <https://doi.org/10.1016/j.scitotenv.2022.154105>.
 27. Witte EC, Lambers Heerspink HJ, de Zeeuw D, Bakker SJ, de Jong PE, Gansevoort R. First morning voids are more reliable than spot urine samples to assess microalbuminuria. *J Am Soc Nephrol*. 2009;20(2):436-43. Available:<https://doi.org/10.1681/ASN.2008030292>.
 28. Birder LA, Van Kerrebroeck PEV. Pathophysiological Mechanisms of Nocturia and Nocturnal Polyuria: The Contribution of Cellular Function, the Urinary Bladder Urothelium, and Circadian Rhythm. *Urology*. 2019 Nov;133S:14-23. Available:<https://doi.org/10.1016/j.urology.2019.07.020>.
 29. Chevalier RL, Norwood VF. 124 - Functional Development of the Kidney in Utero, ed(s): Polin RA, Fox WW, Abman SH, Fetal and Neonatal Physiology (Fourth Edition), W.B. Saunders, 2011:1316-1322, ISBN 9781416034797. Available:<https://doi.org/10.1016/B978-1-4160-3479-7.10124-7>
 30. Sands JM, Layton HE. Chapter 40 - The Urine Concentrating Mechanism and Urea Transporters, ed(s): Alpern RJ, Hebert SC. Seldin and Giebisch's The Kidney (Fourth Edition), Academic Press. 2008:1143-1178. ISBN 9780120884889, Available:<https://doi.org/10.1016/B978-012088488-9.50043-7>.
 31. E T Moore R, Rehkämper M, Kreissig K, Strekopytov S, Lerner F. Determination of major and trace element variability in healthy human urine by ICP-QMS and specific gravity normalisation. *RSC Adv*. 2018;8(66):38022-38035. Available:<https://doi.org/10.1039/c8ra06794e>.
 32. Center for Substance Abuse Treatment. Substance Abuse: Clinical Issues in Intensive Outpatient Treatment. Rockville (MD): Substance Abuse and Mental Health Services Administration (US);. (Treatment Improvement Protocol (TIP) Series, No. 47.) Appendix B. Urine Collection and Testing Procedures and Alternative Methods for Monitoring Drug Use; 2006. Available:<https://www.ncbi.nlm.nih.gov/books/NBK64092/>
 33. Kennedy AD, Miller MJ, Beebe K, Wulff JE, Evans AM, Miller LA, Sutton VR, Sun Q, Elsea SH. Metabolomic Profiling of Human Urine as a Screen for Multiple Inborn Errors of Metabolism. *Genet Test Mol Biomarkers*. 2016;20(9):485-95. Available:<https://doi.org/10.1089/gtmb.2015.0291>
 34. Llor C, Moragas A, Aguilar-Sánchez M, García-Sangenís A, Monfà R, Morros R. Best methods for urine sample collection for diagnostic accuracy in women with urinary tract infection symptoms: a

- systematic review. *Fam Pract.* 2023; 40(1):176-182.
DOI:<https://doi.org/10.1093/fampra/cmaw058>.
35. Bates BN. Interpretation of Urinalysis and Urine Culture for UTI Treatment. *US Pharm.* 2013;38(11):65-68.
 36. Delanghe J, Speeckaert M. Preanalytical requirements of urinalysis. *Biochem Med (Zagreb).* 2014;24(1):89-104.
Available:<https://doi.org/10.11613/BM.2014.011>
 37. Froom P, Bieganiec B, Ehrenrich Z, Barak M. Stability of common analytes in urine refrigerated for 24 h before automated analysis by test strips. *Clin Chem.* 2000 Sep;46(9):1384-6.
 38. Remer T, Montenegro-Bethancourt G, Shi L. Long-term urine biobanking: storage stability of clinical chemical parameters under moderate freezing conditions without use of preservatives. *Clin Biochem.* 2014;47(18):307-11.
Available:<https://doi.org/10.1016/j.clinbiochem.2014.09.009>.
 39. Ford RB, Mazzaferro EM (eds). Section 4 - Diagnostic and Therapeutic Procedures. In book *Kirk & Bistner's Handbook of Veterinary Procedures and Emergency Treatment (Ninth Edition)*. W.B. Saunders. 2012:442-550.
ISBN 9781437707984.
Available:<https://doi.org/10.1016/B978-1-4377-0798-4.00004-9>.
 40. Haider MZ, Annamaraju P. Bladder Catheterization. [Updated 2023 Aug 8]. In: *StatPearls [Internet]*. Treasure Island (FL): StatPearls Publishing; 2024
Available:<https://www.ncbi.nlm.nih.gov/books/NBK560748/>
 41. McGillivray D, Mok E, Mulrooney E, Kramer MS. A head-to-head comparison: "clean-void" bag versus catheter urinalysis in the diagnosis of urinary tract infection in young children. *J Pediatr.* 2005;147(4):451-6.
Available:<https://doi.org/10.1016/j.jpeds.2005.05.007>.
 42. Llor C. Midstream versus first-void urine samples. *British Journal of General Practice* 2022; 72 (717): 158.
<https://doi.org/10.3399/bjgp22X718937>
 43. Demonchy D, Ciais C, Fontas E, Berard E, Bréaud J, Rohrlisch PS, et al. Evaluation of bladder stimulation as a non-invasive technique for urine collection to diagnose urinary tract infection in infants under 6 months: a randomized multicenter study ("EE-Sti.Ve.N"). *Trials.* 2019;20:783.
Available:<https://doi.org/10.1186/s13063-019-3914-2>
 44. Kaufman J, Temple-Smith M, Sanci L. Urine sample collection from young pre-continent children: common methods and the new Quick-Wee technique. *Br J Gen Pract.* 2019;70(690):42-43.
Available:<https://doi.org/10.3399/bjgp20X707705>.
 45. Clothier JC, Wright AJ. Dysfunctional voiding: the importance of non-invasive urodynamics in diagnosis and treatment. *Pediatr Nephrol.* 2018;33(3):381-394.
Available:<https://doi.org/10.1007/s00467-017-3679-3>.
 46. Jenner R, Afzalnia S. Best evidence topic report. Clean catch or bag specimen in UTI in non toilet trained children? *Emerg Med J.* 2006;23(3):219-20.
Available:<https://doi.org/10.1136/emj.2006.034314>.
 47. Akanmode A, Ekabua J, Eketunde A, et al. Urethral catheterization: a review of the indications, techniques, and complications of male urethral catheterization for general medical practice. *Series Endo Diab Met.* 2020;2(3):66-74.
 48. Peters A, Medina-Blasini Y. Suprapubic Aspiration. [Updated 2023 May 1]. In: *StatPearls [Internet]*. Treasure Island (FL): StatPearls Publishing; 2024
Available:<https://www.ncbi.nlm.nih.gov/books/NBK557545/>
 49. Van Der Pol B, Rao A, Nye MB, Chavoustie S, Ermel A, Kaplan C, et al. *Trichomonas vaginalis* Detection in Urogenital Specimens from Symptomatic and Asymptomatic Men and Women by Use of the cobas TV/MG Test. *J Clin Microbiol.* 2021;59(10):e0026421.
Available:<https://doi.org/10.1128/JCM.00264-21>.
 50. Ahuja A, Das P, Durgapal P, Saini A, Dogra PN, Mathur SR, Iyer VK. Microfilaria in a patient of achylous hematuria: A rare finding in urine cytology. *J Cytol.* 2012;29(2):147-8.
Available:<https://doi.org/10.4103/0970-9371.97163>.
 51. Kishore M, Kumar V, Kaushal M, Gomber A. Cytology of achylous hematuria: A clue to an underlying uncommon clinical scenario. *Cytojournal.* 2018;15:30.
DOI:https://doi.org/10.4103/cytojournal.cytjournal_11_18.

52. Santos LL, Santos J, Gouveia MJ, Bernardo C, Lopes C, Rinaldi G, Brindley PJ, Costa JMCD. Urogenital Schistosomiasis-History, Pathogenesis, and Bladder Cancer. *J Clin Med.* 2021; 10(2):205. Available: <https://doi.org/10.3390/jcm10020205>.
53. Almaw A, Berhan A, Solomon Y, Malkamu B, Eyayu T, Workineh L, Mekete G, Yayehrad AT. *Balantidium coli*; Rare and Accidental Finding in the Urine of Pregnant Woman: Case Report. *Int Med Case Rep J.* 2022;15:105-109. Available: <https://doi.org/10.2147/IMCRJ.S355536>.
54. Singh S, Dash SC. Paramecium colonizing urinary tract of a patient on dialysis: a rare entity. *Nephron.* 1992;62(2):243-4. Available: <https://doi.org/10.1159/000187049>.
55. Beyer AK, Currea GCC, Holm A. Validity of microscopy for diagnosing urinary tract infection in general practice – a systematic review. *Scandinavian Journal of Primary Health Care,* 2019;37(3): 373–379. Available: <https://doi.org/10.1080/02813432.2019.1639935>.
56. Mor N, Tekdoğan UY, Bağcıoğlu M. Parasitic Diseases of Urinary Tract. *Middle Black Sea Journal of Health Science* December 2016;2(3):13-20
57. Rocha CFD, Bergallo HG, Bittencourt EB. More than just invisible inhabitants: parasites are important but neglected components of the biodiversity. *Zoologia (Curitiba).* 2016;33:(03). Available: <https://doi.org/10.1590/S1984-4689zool-20150198>
58. Eisenstein M. Overlooked and underfunded: neglected diseases exert a toll. *Nature.* 2021;598(7882):20-22. Available: <https://doi.org/10.1038/d41586-021-02912-w>
59. Baba SM, Sada AB, Haliru S, Abdulrahman Y, Ribah MM, Belko H et al. Incidental Finding of Urinary Schistosomiasis in a Young Adult: Radiologic Features and a Case Report. *Journal of Medical Research and Health Sciences.* 2021;1187–1191. Available: <https://doi.org/10.15520/jmrhs.v4i2.321>
60. Amdani S, Sathyaprasad A, Thomas AP, Mendez M, Gose-Balakrishnan E, Khanna S. Incidental finding in a patient with trauma and hematuria. *International Journal of Case Reports and Images.* 2012;3(10):24–27. Available: <https://doi.org/10.5348/ijcri-2012-10-193-CR-6>
61. Blake DR, Duggan A, Joffe A. Use of Spun Urine to Enhance Detection of *Trichomonas vaginalis* in Adolescent Women. *Arch Pediatr Adolesc Med.* 1999;153(12):1222-1225. Available: <https://doi.org/10.1001/archpedi.153.12.1222>
62. Gour B, Sharma T, Bhatt G, Dhingra B. *Enterobius vermicularis*: An unusual cause of recurrent urinary tract infestation in a 7-year-old girl: case report and review of the literature. *Tropical Doctor.* 2015;45. Available: <https://doi.org/10.1177/0049475514566872>.
63. Ibironke OA, Phillips AE, Garba A, Lamine SM, Shiff C. Diagnosis of *Schistosoma haematobium* by detection of specific DNA fragments from filtered urine samples. *Am J Trop Med Hyg.* 2011;84(6):998-1001. Available: <https://doi.org/10.4269/ajtmh.2011.10-0691>.
64. Lough ME, Shradar E, Hsieh C, Hedlin H. Contamination in Adult Midstream Clean-Catch Urine Cultures in the Emergency Department: A Randomized Controlled Trial. *J Emerg Nurs.* 2019;45(5):488-501. Available: <https://doi.org/10.1016/j.jen.2019.06.001>.
65. Soriano A, Sansone S, Arora E, Arya L, Andy U. Risk of Contamination of Voided Urine Specimen in Women With Pelvic Organ Prolapse. *Female Pelvic Med Reconstr Surg.* 2020;26(8):488-492. Available: <https://doi.org/10.1097/SPV.0000000000000760>.
66. Šoba B, Skvarč M, Matičič M. Trichomoniasis: a brief review of diagnostic methods and our experience with real-time PCR for detecting infection. *Acta Dermatovenerol Alp Pannonica Adriat.* 2015;24(1):7-10. Available: <https://doi.org/10.15570/actaapa.2015.3>.
67. Sutton M, Sternberg M, Koumans EH, McQuillan G, Berman S, Markowitz L. The Prevalence of *Trichomonas vaginalis* Infection among Reproductive-Age Women in the United States, 2001–2004, *Clinical Infectious Diseases,* Volume 45, Issue 10, 15 November. 2007;1319–1326. Available: <https://doi.org/10.1086/522532>
68. Anonymous. *Trichomonas vaginalis*: A Frequently Overlooked Sexually

- Transmitted Pathogen in Males. AAP Grand Rounds May. 2007;17(5):51–52. Available:<https://doi.org/10.1542/gr.17-5-51>
69. Fluker JL. The perils of promiscuity. *Journal of Psychosomatic Research*. 1983;27(2):153-6. Available:[https://doi.org/10.1016/0022-3999\(83\)90092-2](https://doi.org/10.1016/0022-3999(83)90092-2).
70. Kissinger P, Adamski A. Trichomoniasis and HIV interactions: a review. *Sex Transm Infect*. 2013;89(6):426-33. Available:<https://doi.org/10.1136/sextrans-2012-051005>.
71. McClelland RS, Sangaré L, Hassan WM, Lavreys L, Mandaliya K, Kiarie J, et al. Infection with *Trichomonas vaginalis* Increases the Risk of HIV-1 Acquisition. *The Journal of Infectious Diseases*. 2007;195(5):698–702, Available:<https://doi.org/10.1086/511278>
72. Anderson BL, Firnhaber C, Liu T, Swarts A, Siminya M, Ingersoll J, Caliendo AM, Cu-Uvin S. Effect of trichomoniasis therapy on genital HIV viral burden among African women. *Sex Transm Dis*. 2012;39(8):638-42. Available:<https://doi.org/10.1097/OLQ.0b013e31825725ad>.
73. Van Gerwen OT, Craig-Kuhn MC, Jones AT, Schroeder JA, Deaver J, Buekens P, Kissinger PJ, Muzny CA. Trichomoniasis and adverse birth outcomes: a systematic review and meta-analysis. *BJOG*. 2021;128(12):1907-1915. Available:<https://doi.org/10.1111/1471-0528.16774>.
74. Stukus KS, Buckingham D, Cohen DM. Increasing *Trichomonas vaginalis* testing for high-risk adolescents a pediatric emergency department. *Pediatr Qual Saf*. 2019;4(2):e140. Available:<https://doi.org/10.1097/pq9.000000000000140>.
75. Vais RD, Heli H, Sattarahmady N, Barazesh A. A novel and ultrasensitive label-free electrochemical DNA biosensor for *Trichomonas vaginalis* detection based on a nanostructured film of poly(ortho-aminophenol). *Synthetic Metals*. 2022; 287:117082. Available:<https://doi.org/10.1016/j.synthmet.2022.117082>.
76. Gaydos CA, Klausner JD, Pai NP. Rapid and point-of-care tests for the diagnosis of *Trichomonas vaginalis* in women and men. *Sexually Transmitted Infections* 2017;93:S31-S35. Available:<https://doi.org/10.1136/sextrans-2016-053063>
77. Molgora BM, Mukherjee SK, Baumel-Alterzon S, Santiago FM, Muratore KA, Sisk AE Jr, Mercer F, Johnson PJ. *Trichomonas vaginalis* adherence phenotypes and extracellular vesicles impact parasite survival in a novel in vivo model of pathogenesis. *PLoS Negl Trop Dis*. 2021;17(10):e0011693. Available:<https://doi.org/10.1371/journal.pntd.0011693>.
78. Lin WC, Chang WT, Chang TY, Shin JW. The Pathogenesis of Human Cervical Epithelium Cells Induced by Interacting with *Trichomonas vaginalis*. *PLoS One*. 2015;10(4):e0124087. Available:<https://doi.org/10.1371/journal.pone.0124087>.
79. ter Kuile BH. Adaptation of the carbon metabolism of *Trichomonas vaginalis* to the nature and availability of the carbon source. *Microbiology (Reading)*. 1994;140(Pt 9):2503-10. Available:<https://doi.org/10.1099/13500872-140-9-2503>.
80. Lustig G, Ryan CM, Secor WE, Johnson PJ. *Trichomonas vaginalis* contact-dependent cytolysis of epithelial cells. *Infect Immun*. 2013;81(5):1411-9. Available:<https://doi.org/10.1128/IAI.01244-12>
81. Muthusamy S, Elangovan S. A Study on the Prevalence of Genital Trichomoniasis among Female Outpatients Attending Sexually Transmitted Infection Clinic in a Tertiary Care Hospital. *J Lab Physicians*. 2017;9(1):16-19. Available:<https://doi.org/10.4103/0974-2727.187920>.
82. Menezes CB, Frasson AP, Tasca T. Trichomoniasis - are we giving the deserved attention to the most common non-viral sexually transmitted disease worldwide? *Microb Cell*. 2016;3(9):404-419. Available:<https://doi.org/10.15698/mic2016.09.526>.
83. Krieger JN. Trichomoniasis in men: old issues and new data. *Sex Transm Dis*. 1995;22(2):83-96.
84. Karunasinghe N. Zinc in Prostate Health and Disease: A Mini Review. *Biomedicine*. 2022;10(12):3206.

- Available:<https://doi.org/10.3390/biomedicines10123206>.
85. Prasad AS. Zinc is an Antioxidant and Anti-Inflammatory Agent: Its Role in Human Health. *Front Nutr.* 2014;1:14. Available:<https://doi.org/10.3389/fnut.2014.00014>.
86. Krieger JN, Rein MF. Zinc sensitivity of *Trichomonas vaginalis*: in vitro studies and clinical implications. *J Infect Dis.* 1982;146(3):341–345. Available:<https://doi.org/10.1093/infdis/146.3.341>
87. Gómez-Conde E, Mena-López R, Hernández-Jaúregui P, González-Camacho M, Arroyo R. *Trichomonas vaginalis*: chromatin and mitotic spindle during mitosis. *Exp Parasitol.* 2000;96(3):130-8. Available:<https://doi.org/10.1006/expr.2000.4551>.
88. Yusof A, Kumar S. Ultrastructural changes during asexual multiple reproduction in *Trichomonas vaginalis*. *Parasitol Res.* 2012;110(5):1823-8. Available:<https://doi.org/10.1007/s00436-011-2705-9>.
89. Dias-Lopes G, Wiśniewski JC, de Souza NP, Vidal VE, Padrón G, Britto C, et al. In-Depth Quantitative Proteomic Analysis of Trophozoites and Pseudocysts of *Trichomonas vaginalis*. *Journal of Proteome Research.* 2018;17(11):3704-3718. Available:<https://doi.org/10.1021/acs.jproteome.8b00343>
90. Hued NI, Casero RD. Supervivencia de *Trichomonas vaginalis* en el medio ambiente [Survival of *Trichomonas vaginalis* in the environmental media]. *Rev Argent Microbiol.* 2003;35(2):113-5.
91. Wølner-Hanssen P, Krieger JN, Stevens CE, Kiviat NB, Koutsky L, Critchlow C, DeRouen T, Hillier S, Holmes KK. Clinical manifestations of vaginal trichomoniasis. *JAMA.* 1989;261(4):571-6. Available:<https://doi.org/10.1001/jama.1989.03420040109029>.
92. Doxtader EE, Elsheikh TM. Diagnosis of trichomoniasis in men by urine cytology. *Cancer Cytopathol.* 2017;125(1):55-59. DOI: <https://doi.org/10.1002/cncy.21778>.
93. Lawing LF, Hedges SR, Schwebke JR. Detection of trichomonosis in vaginal and urine specimens from women by culture and PCR. *J Clin Microbiol.* 2000;38(10):3585-8. Available:<https://doi.org/10.1128/JCM.38.10.3585-3588.2000>.
94. Patil MJ, Nagamoti JM, Metgud SC. Diagnosis of *Trichomonas Vaginalis* from Vaginal Specimens by Wet Mount Microscopy, In Pouch TV Culture System, and PCR. *J Glob Infect Dis.* 2012;4(1):22-5. Available:<https://doi.org/10.4103/0974-777X.93756>.
95. Lifshitz E, Kramer L. Outpatient Urine Culture: Does Collection Technique Matter? *Arch Intern Med.* 2000;160(16):2537–2540. Available:<https://doi.org/10.1001/archinte.160.16.2537>
96. Hayward G, Mort S, Yu LM, Voysey M, Glogowska M, Croxson C, et al. Urine collection devices to reduce contamination in urine samples for diagnosis of uncomplicated UTI: a single-blind randomised controlled trial in primary care. *British Journal of General Practice* 2022;72(716): e225-e233. Available:<https://doi.org/10.3399/BJGP.2021.0359>
97. Shah P, Thornton I, Turrin D, et al. Informed Consent. [Updated 2023 Jun 5]. In: StatPearls [Internet]. Treasure Island (FL): StatPearls Publishing; 2024. Available:<https://www.ncbi.nlm.nih.gov/books/NBK430827/>
98. Hoover AC, Segal RS, Zimmerman MB, Lee-Son K, Porterfield HS, Stewart SA, Rysavy MA. Urine Trouble: Reducing Midstream Clean Catch Urine Contamination Among Children 3-17 Years Old. *Pediatrics.* 2021;148(2): e2020049787. Available:<https://doi.org/10.1542/peds.2020-049787>.
99. Rawla P, Sharma S. Enterobius Vermicularis. [Updated 2023 Aug 1]. In: StatPearls [Internet]. Treasure Island (FL): StatPearls Publishing; 2024. Available:<https://www.ncbi.nlm.nih.gov/books/NBK536974/>
100. Paknazhad N, Mowlavi G, Dupouy Camet J, Jelodar ME, Mobedi I, Makki M, Kia EB, Rezaeian M, Mohebbali M, Sarlak S, Najafi F. Paleoparasitological evidence of pinworm (*Enterobius vermicularis*) infection in a female adolescent residing in ancient Tehran (Iran) 7000 years ago. *Parasit Vectors.* 2016;9:33. Available:<https://doi.org/10.1186/s13071-016-1322-y>.

101. Nath TC, Eom KS, Choe S, Mukutmoni M, Khanum H, Bhuiyan JU, Islam KM, Islam S, Zohra F, Park H, Lee D. An update of intestinal helminth infections among urban slum communities in Bangladesh. *IJID Reg.* 2022;5:1-7. Available: <https://doi.org/10.1016/j.ijregi.2022.08.004>.
102. Feleke BE, Beyene MB, Feleke TE, Jember TH, Abera B. Intestinal parasitic infection among household contacts of primary cases, a comparative cross-sectional study. *PLoS One.* 2019;14(10):e0221190. Available: <https://doi.org/10.1371/journal.pone.0221190>.
103. Hsiao YC, Wang JH, Chu CH, Chang YH, Chang YC, Jan RH, Chu SY, Yang SH, Chen JS, Chen MC. Is pinworm infection still a public health concern among children in resource-rich regions? Trends in pinworm infection prevalence and associated factors among children in Hualien County, Taiwan: a retrospective cross-sectional study. *BMC Public Health.* 2022;22(1):2200. Available: <https://doi.org/10.1186/s12889-022-14641-4>.
104. Idowu OA, Babatunde O, Soniran T, Adediran A. Parasitic infections in finger-sucking school age children. *Pediatr Infect Dis J.* 2011;30(9):791-2. Available: <https://doi.org/10.1097/INF.0b013e31821e8449>.
105. Kochan P, Pietrzyk A, Bulanda M. Human pinworm infection may be an underestimated sexually transmitted problem. *World J Med Images Videos Cases* 2015;1:e4-6.
106. Wendt S, Trawinski H, Schubert S, Rodloff AC, Mössner J, Lübbert C. The Diagnosis and Treatment of Pinworm Infection. *Dtsch Arztebl Int.* 2019;116(13):213-219. Available: <https://doi.org/10.3238/arztebl.2019.0213>.
107. Jain S, Shah I. Recurrent pinworm infestation. *Pediatr Oncall J.* 2022;19. Available: <https://doi.org/10.7199/ped.oncall.2022.39>
108. Alvar J, Alves F, Bucheton B, Burrows L, Büscher P, Carrillo E, Felger I, Hübner MP, Moreno J, Pinazo MJ, Ribeiro I, Sosa-Estani S, Specht S, Tarral A, Wourgaft NS, Bilbe G. Implications of asymptomatic infection for the natural history of selected parasitic tropical diseases. *Semin Immunopathol.* 2020;42(3):231-246. Available: <https://doi.org/10.1007/s00281-020-00796-y>.
109. Khubchandani IT, Bub DS. Parasitic Infections. *Clin Colon Rectal Surg.* 2019;32(5):364-371. Available: <https://doi.org/10.1055/s-0039-1687832>.
110. Song SG, Kim SH. Pruritus ani. *J Korean Soc Coloproctol.* 2011;27(2):54-7. Available: <https://doi.org/10.3393/jksc.2011.27.2.54>.
111. Ok UZ, Ertan P, Limoncu E, Ece A, Ozbakkaloglu B. Relationship between pinworm and urinary tract infections in young girls. *APMIS.* 1999;107(5):474-6. Available: <https://doi.org/10.1111/j.1699-0463.1999.tb01582.x>.
112. Leung AKC, Lam JM, Barankin B, Wong AHC, Leong KF, Hon KL. Pinworm (*Enterobius Vermicularis*) Infestation: An Updated Review. *Curr Pediatr Rev*; 2024. DOI: <https://doi.org/10.2174/0115733963283507240115112552>.
113. Sammour ZM, Gomes CM, Tome ALF, Bruschini H, Srougi M. Prolonged irritative voiding symptoms due to *Enterobius vermicularis* bladder infestation in an adult patient. *Braz J Infect Dis.* 2008;12(4):352-. Available: <https://doi.org/10.1590/S1413-86702008000400020>
114. Zahariou A, Karamouti M, Papaioannou P. *Enterobius vermicularis* in the male urinary tract: a case report. *J Med Case Rep.* 2007;1:137. Available: <https://doi.org/10.1186/1752-1947-1-137>.
115. Adogo LY, Oyewole EA, Anyanwu NCJ, Omebije PE. Prevalence and Correlates of *Gardnerella vaginalis* and *Trichomonas vaginalis* among Female Students in Bingham University. *Int. J. Trop. Dis. Health.* [Internet]. 2016 Dec. 6 [cited 2024;20(3):1-8. Available: <https://journalijtdh.com/index.php/IJTDH/article/view/259>
116. Nwokah EG, Monday ZM, Azike CA. Improving Detection of *Trichomonas vaginalis* Infection among Adult Females in a Resource-poor Setting in Ogoniland, Niger Delta, Nigeria. *Asian J. Res. Infect. Dis.* [Internet]. 2019 May 9 [cited 2024 May 19];2(2):1-5. Available: <https://journalajrid.com/index.php/AJRID/article/view/18>

117. Kissinger P. Trichomonas vaginalis: a review of epidemiologic, clinical and treatment issues. BMC infectious diseases. 2015;15:1-8.

© Copyright (2024): Author(s). The licensee is the journal publisher. This is an Open Access article distributed under the terms of the Creative Commons Attribution License (<http://creativecommons.org/licenses/by/4.0>), which permits unrestricted use, distribution, and reproduction in any medium, provided the original work is properly cited.

Peer-review history:

The peer review history for this paper can be accessed here:

<https://www.sdiarticle5.com/review-history/117870>